

# SonoCalc™ IMT Scan Report

Common Carotid Artery Intima-Media Thickness (IMT) V 3.0.0.1

## BAUMGARTNER, ALAN

Age at Exam: 64  
Gender: M  
Ethnic Origin: White or Other  
Patient ID: 08-25-54 M  
Exam. Date: 04-01-2019  
Report Created: 01-07-2021  
Referring Dr.: 695

### Average CCA Mean IMT:

Average of individual mean IMT measurements

**0.906mm**

Average CCA Mean IMT Compared to Male Population

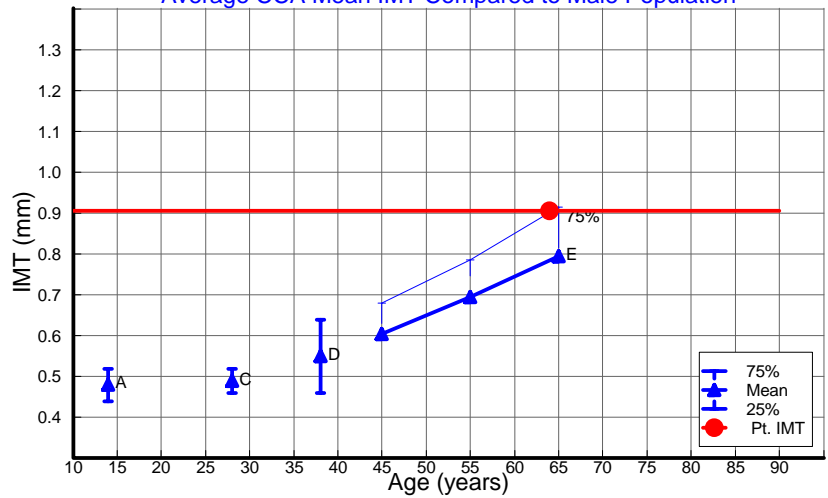

### Average CCA Max Region IMT:

Average of individual 1 mm Max Region measurements

**1.103mm**

Average CCA Max Region IMT Compared to Male Population



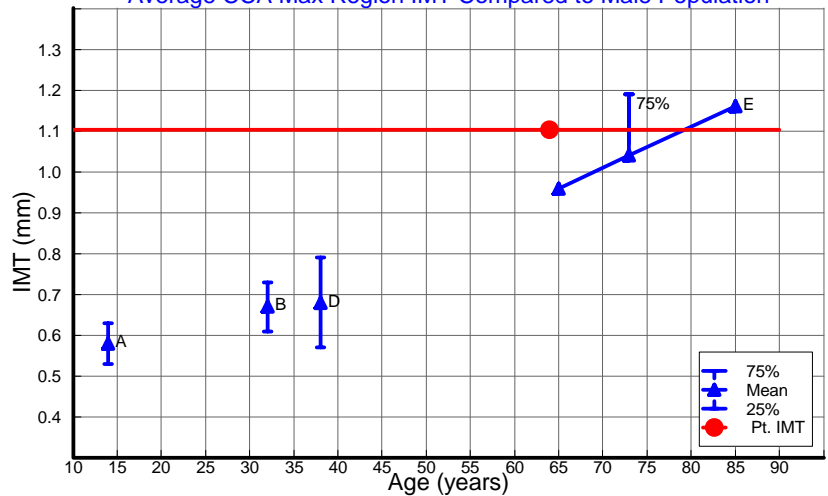

### Comments:

Right: CCA 1.1; Bulb 1.2 trv; Internal Carotid n/v  
Left: CCA .8; Bulb .7; Internal Carotid .7 trv  
Doppler was used bilaterally.  
Left ICA T is a long view of what appears to be the left bulb, this image is the same image labelled L5. Unable to measure L5,L2, L8, measured LCCA labelled L5

A Tonstad, S (1996) Arterioscler Thromb D Tonstad, S (1998) Eur J Clin Invest  
B Urbina, E (2002) Am J Cardiol E Aminbakhsh, A (1999) Clin Invest Med  
C Oren, A (2003) Arch Intern Med.

See User Guide for complete references. All reference data is 10mm distal CCA and is primarily from white populations with no coronary history. Consult your Doctor for information on race differences.

SonoCalc™ IMT



Your Doctor should interpret this IMT result in conjunction with your other risk factors. Medical decision making takes a multitude of factors into account, and risk factor modification should be made in consultation with your Doctor .