

SonoCalc™ IMT Scan Report

Common Carotid Artery Intima-Media Thickness (IMT) V 3.0.0.1

SHIVELY, RICHARD

Age at Exam: 60
 Gender: M
 Ethnic Origin: White or Other
 Patient ID: 02-21-59 M
 Exam. Date: 01-16-2020
 Report Created: 01-24-2020
 Referring Dr.: @725

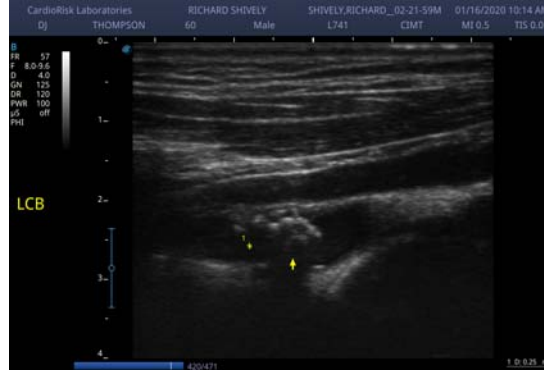

Average CCA Mean IMT:

Average of individual mean IMT measurements

0.999mm

Average CCA Mean IMT Compared to Male Population

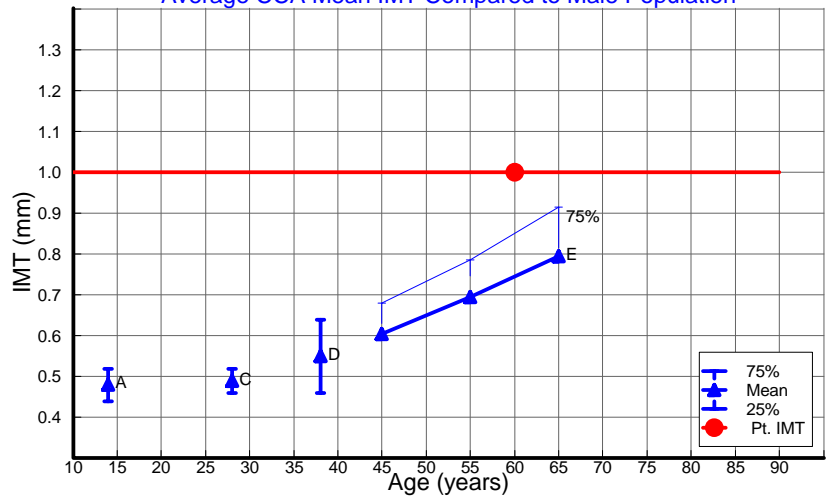

Average CCA Max Region IMT:

Average of individual 1 mm Max Region measurements

1.222mm

Average CCA Max Region IMT Compared to Male Population

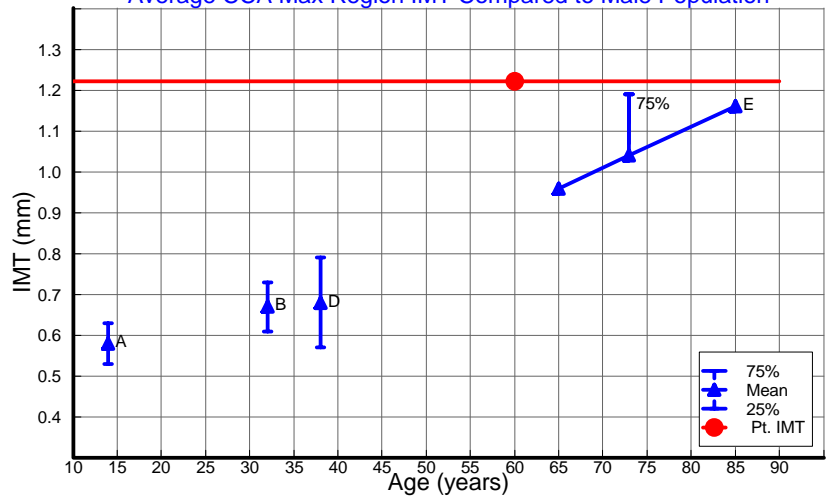

Comments:

Right CCA 1.4 H; Bulb 1.4 E; Internal Carotid n/v
 Left CCA 1.5 H; Bulb 4.9 E; Internal Carotid 1.7 E
 Doppler was used bilaterally. Incidental finding of 2.7 E plaque
 Mid right CCA & 2.3 H plaque mid left CCA outside of protocol
 area. Carotid Stenosis > 50% possible. Complete Doppler
 Flow study may be considered if clinically
 indicated.

A Tonstad, S (1996) Arterioscler Thromb D Tonstad, S (1998) Eur J Clin Invest
 B Urbina, E (2002) Am J Cardiol E Aminbakhsh, A (1999) Clin Invest Med
 C Oren, A (2003) Arch Intern Med.

See User Guide for complete references. All reference data is 10mm distal CCA
 and is primarily from white populations with no coronary history. Consult your
 Doctor for information on race differences.

SonoCalc™ IMT



Your Doctor should interpret this IMT result in conjunction with your other risk factors. Medical decision making takes a multitude of factors into account, and risk factor modification should be made in consultation with your Doctor .