

# SonoCalc™ IMT Scan Report

Common Carotid Artery Intima-Media Thickness (IMT) V 3.0.0.1

## GREENE, RUSS

Age at Exam: 49  
Gender: M  
Ethnic Origin: White or Other  
Patient ID: 09-11-69 M  
Exam. Date: 04-18-2019  
Report Created: 01-09-2020  
Referring Dr.: 695

## Average CCA Mean IMT:

Average of individual mean IMT measurements

**0.731mm**

Average CCA Mean IMT Compared to Male Population

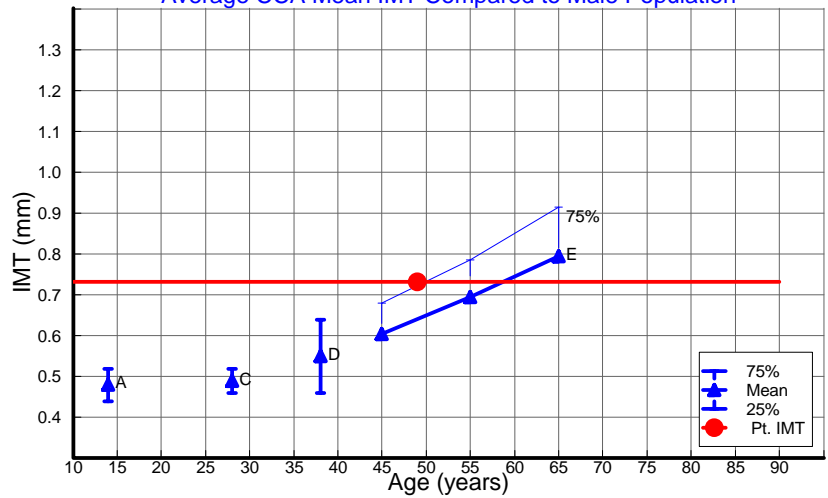

## Average CCA Max Region IMT:

Average of individual 1 mm Max Region measurements

**0.857mm**

Average CCA Max Region IMT Compared to Male Population



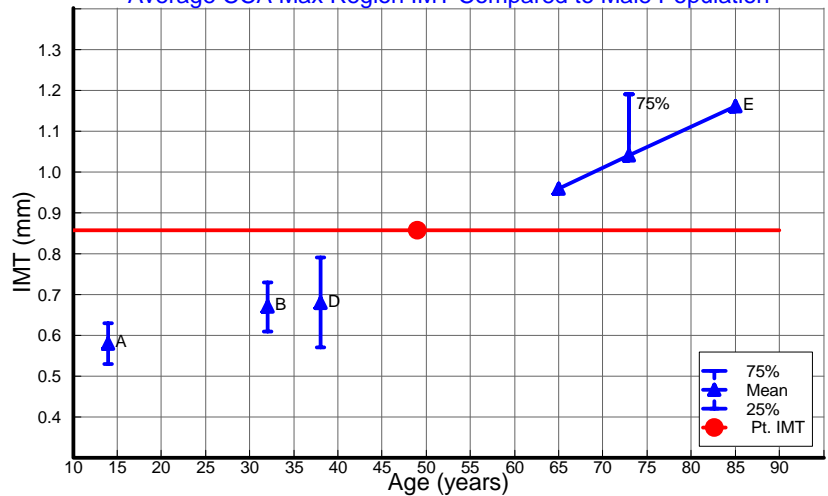

## Comments:

Right: CCA .8; Bulb .9; Internal Carotid 1.2  
Left: CCA .9; Bulb n/v Internal Carotid n/v  
Doppler was used bilaterally.  
LCB and LICA too blurry to measure, image of the left bifurcation with both ECA and ICA seen yet the marker is in the proximal ICA instead of the divider which is clearly seen.

A Tonstad, S (1996) Arterioscler Thromb D Tonstad, S (1998) Eur J Clin Invest  
B Urbina, E (2002) Am J Cardiol E Aminbakhsh, A (1999) Clin Invest Med  
C Oren, A (2003) Arch Intern Med.

See User Guide for complete references. All reference data is 10mm distal CCA and is primarily from white populations with no coronary history. Consult your Doctor for information on race differences.

SonoCalc™ IMT



SonoSite

Your Doctor should interpret this IMT result in conjunction with your other risk factors. Medical decision making takes a multitude of factors into account, and risk factor modification should be made in consultation with your Doctor .