

SonoCalcTM IMT Scan Report

Common Carotid Artery Intima-Media Thickness (IMT) V 3.0.0.1

2019 WITTS, THOMAS

Age at Exam: 73

Gender: M

Ethnic Origin: White or Other

Patient ID: 03-02-46 M

Exam. Date: 11-20-2019

Report Created: 12-09-2020

Referring Dr.: @724

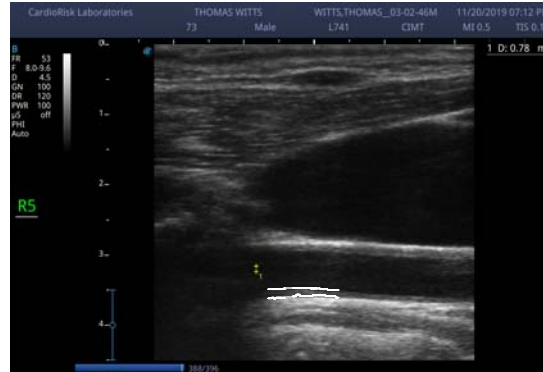

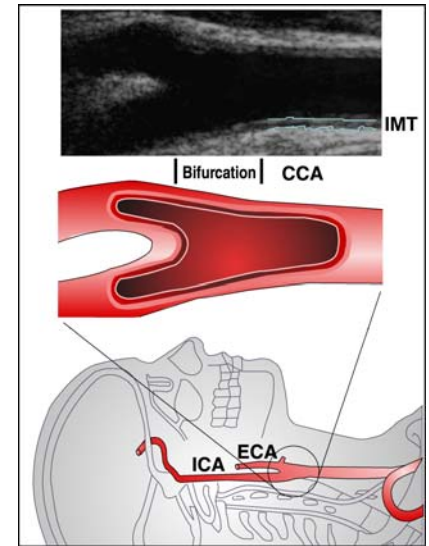

Average CCA Mean IMT:

Average of individual mean IMT measurements

1.000mm

Average CCA Mean IMT Compared to Male Population

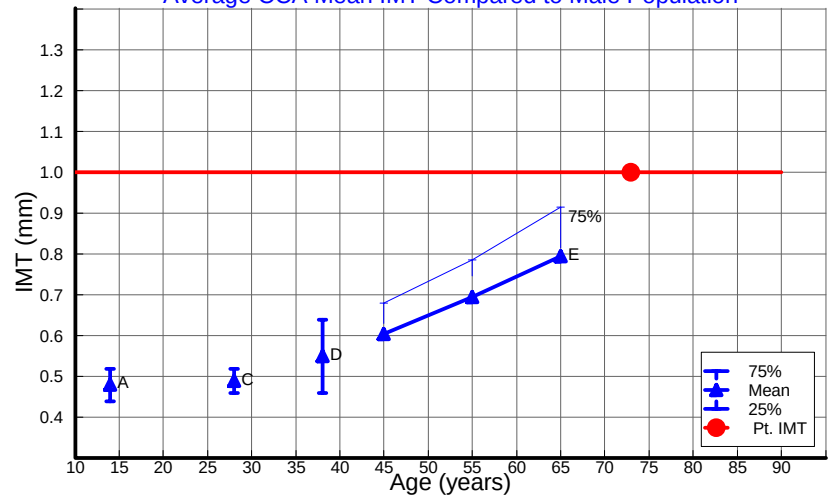

Average CCA Max Region IMT:

Average of individual 1 mm Max Region measurements

1.189mm

Average CCA Max Region IMT Compared to Male Population



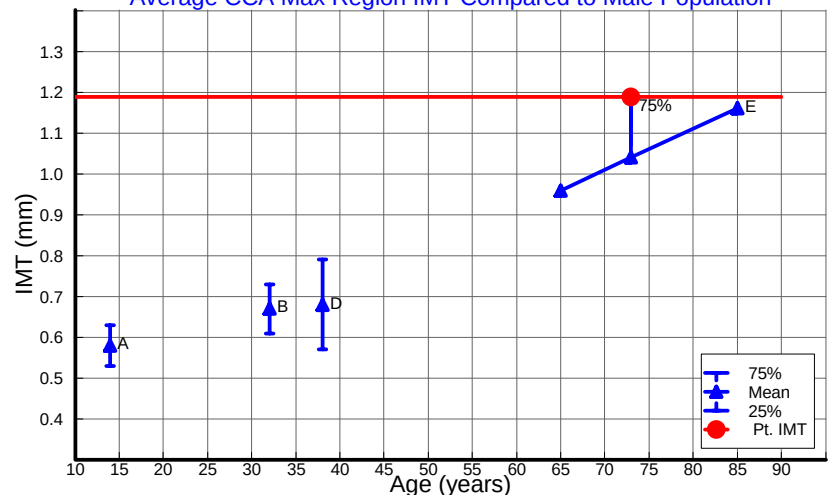

Comments:

Right CCA 1.3 H; Bulb 1.3 H; Internal Carotid 2.2 H**

Left CCA 1.2*; Bulb .7; Internal Carotid 1.0

Doppler was used bilaterally. L8 image is missing; *near wall L5; **trv view; Incidental finding of 1.5 H plaque Mid RCCA, outside of protocol area.

A Tonstad, S (1996) Arterioscler Thromb D Tonstad, S (1998) Eur J Clin Invest
B Urbina, E (2002) Am J Cardiol E Aminbakhsh, A (1999) Clin Invest Med
C Oren, A (2003) Arch Intern Med.

See User Guide for complete references. All reference data is 10mm distal CCA and is primarily from white populations with no coronary history. Consult your Doctor for information on race differences.

SonoCalcTM IMT



Your Doctor should interpret this IMT result in conjunction with your other risk factors. Medical decision making takes a multitude of factors into account, and risk factor modification should be made in consultation with your Doctor .