

SonoCalc™ IMT Scan Report

Common Carotid Artery Intima-Media Thickness (IMT) V 3.0.0.1

MOSER, ROGER

Age at Exam: 74
 Gender: M
 Ethnic Origin: White or Other
 Patient ID: 09-20-47 M
 Exam. Date: 10-18-2021
 Report Created: 10-24-2021
 Referring Dr.: @695

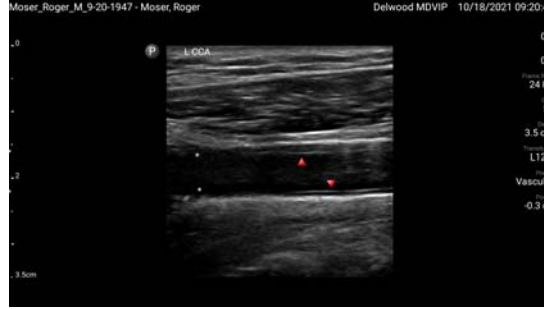

Average CCA Mean IMT:

Average of individual mean IMT measurements

0.808mm

Average CCA Mean IMT Compared to Male Population

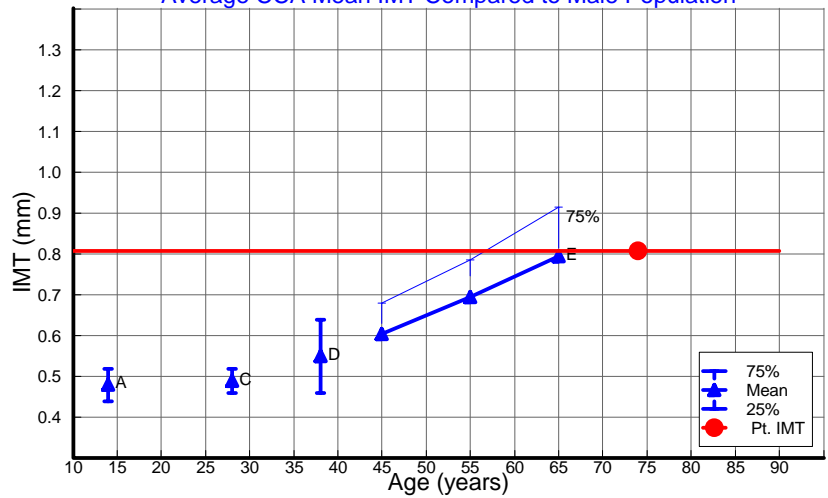

Average CCA Max Region IMT:

Average of individual 1 mm Max Region measurements

0.909mm

Average CCA Max Region IMT Compared to Male Population

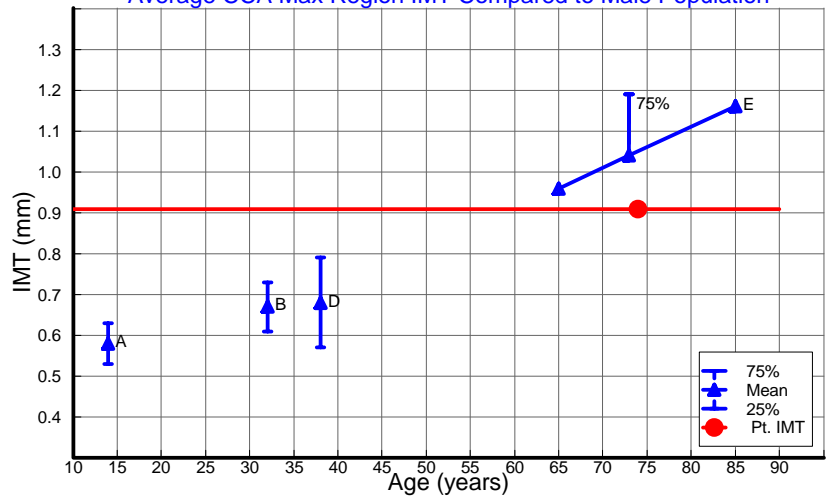

Comments:

Right CCA .8; Bulb 3.7 E; Internal Carotid 1.0
 Left CCA 1.3 H*; Bulb 3.1 E; Internal Carotid 2.0 E
 Doppler was used bilaterally. *near wall; Multiple RCB plaque of at least 2.2 E; Incidental finding of 1.8 H plaque Mid LCCA, outside protocol area. Limited exam due to R5 & R2 having a limited measurable interface.... poor images.

A Tonstad, S (1996) Arterioscler Thromb D Tonstad, S (1998) Eur J Clin Invest
 B Urbina, E (2002) Am J Cardiol E Aminbakhsh, A (1999) Clin Invest Med
 C Oren, A (2003) Arch Intern Med.
 See User Guide for complete references. All reference data is 10mm distal CCA and is primarily from white populations with no coronary history. Consult your Doctor for information on race differences.

SonoCalc™ IMT



Your Doctor should interpret this IMT result in conjunction with your other risk factors. Medical decision making takes a multitude of factors into account, and risk factor modification should be made in consultation with your Doctor .