

SonoCalc™ IMT Scan Report

Common Carotid Artery Intima-Media Thickness (IMT) V 3.0.0.1

LYDDON, BILLY

Age at Exam: 84
 Gender: M
 Ethnic Origin: White or Other
 Patient ID: 07-11-36 M
 Exam. Date: 10-05-2020
 Report Created: 10-15-2020
 Referring Dr.: @695

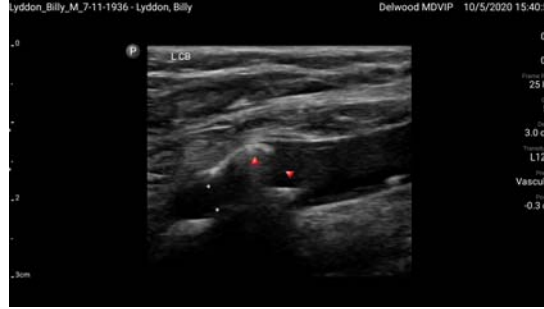

Average CCA Mean IMT:

Average of individual mean IMT measurements

0.888mm

Average CCA Mean IMT Compared to Male Population

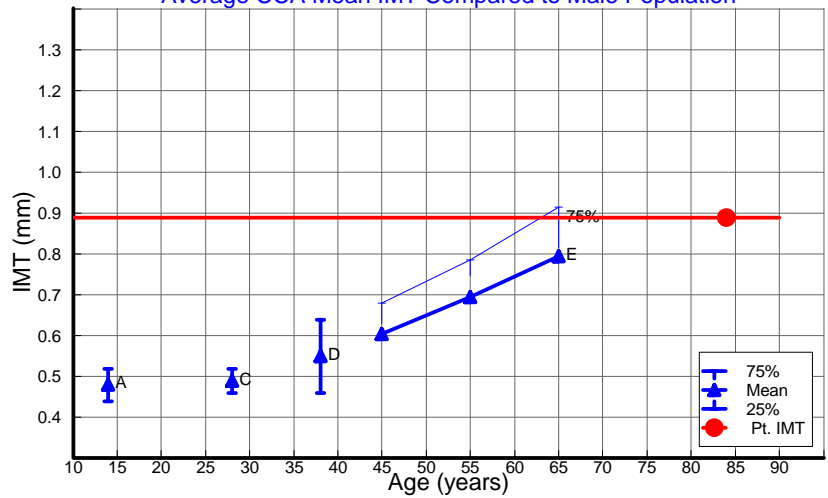

Average CCA Max Region IMT:

Average of individual 1 mm Max Region measurements

1.078mm

Average CCA Max Region IMT Compared to Male Population

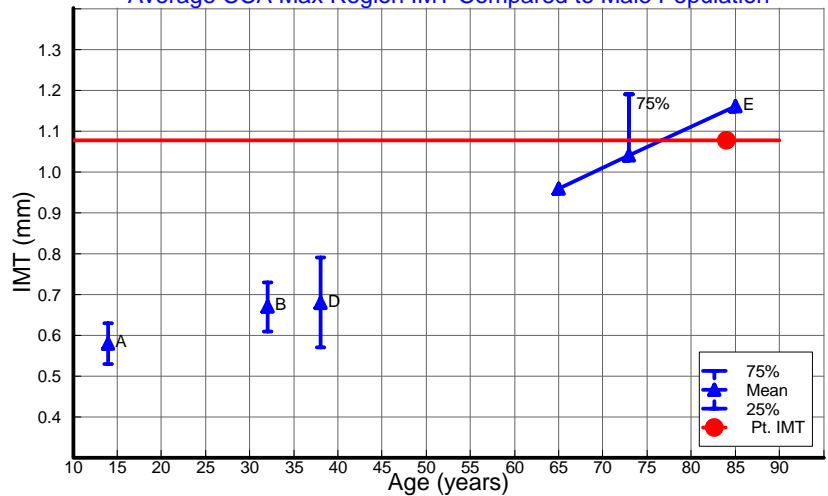

Comments:

Right CCA 1.0; Bulb 4.2 H*; Internal Carotid 1.4 E;
 Left CCA 1.1; Bulb 3.1E; Internal Carotid 2.2E Doppler was used bilaterally. *trv view; Multiple RCB plaque of at least 3.6 E & multiple plaque LCB 2.8 E; Incidental finding of 2.5 E plaque Mid RCCA, outside of protocol area. Carotid Stenosis > 50% possible, complete Doppler Flow study may be considered if clinically indicated.

A Tonstad, S (1996) Arterioscler Thromb D Tonstad, S (1998) Eur J Clin Invest
 B Urbina, E (2002) Am J Cardiol E Aminbakhsh, A (1999) Clin Invest Med
 C Oren, A (2003) Arch Intern Med.

See User Guide for complete references. All reference data is 10mm distal CCA and is primarily from white populations with no coronary history. Consult your Doctor for information on race differences.