

SonoCalc™ IMT Scan Report

Common Carotid Artery Intima-Media Thickness (IMT) V 3.0.0.1

RAPUANO, JOHN

Age at Exam: 71
 Gender: M
 Ethnic Origin: White or Other
 Patient ID: 04-26-51 M
 Exam. Date: 10-05-2022
 Report Created: 10-13-2022
 Referring Dr.: @499

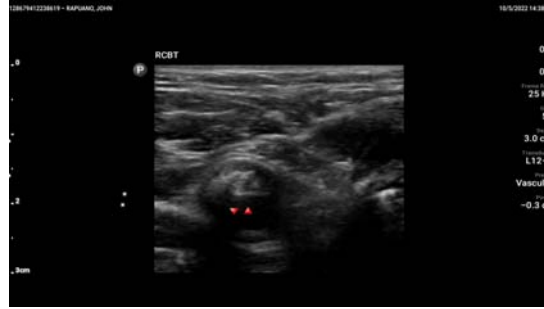

Average CCA Mean IMT:

Average of individual mean IMT measurements

1.320mm

Average CCA Mean IMT Compared to Male Population



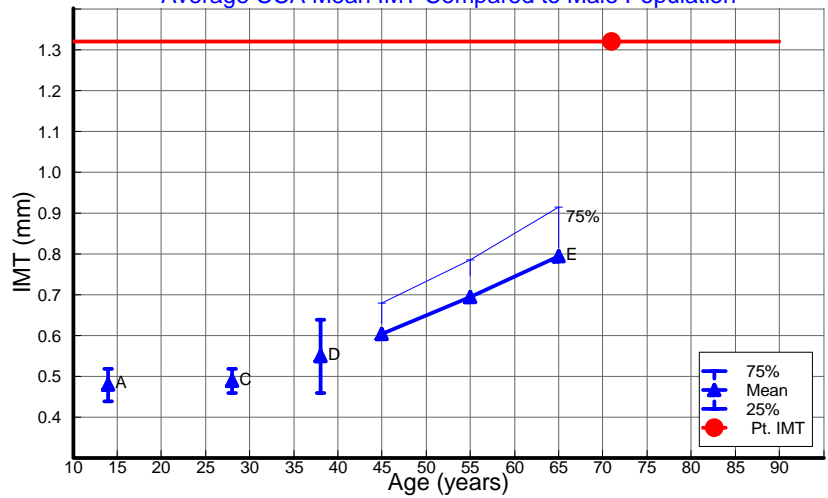

Average CCA Max Region IMT:

Average of individual 1 mm Max Region measurements

1.481mm

Average CCA Max Region IMT Compared to Male Population



Comments:

Right CCA 1.2; Bulb 5.0 H; Internal Carotid 2.4 H
 Left CCA 2.4 H*; Bulb 2.3 H; Internal Carotid 1.9 H
 Doppler was used bilaterally.*near wall; Incidental finding of 3.1 H H plaque Mid LCCA, outside of protocol area. Right Carotid st enosis >50% possible. Complete doppler flow study may be considered if clinically indicated.

A Tonstad, S (1996) Arterioscler Thromb D Tonstad, S (1998) Eur J Clin Invest
 B Urbina, E (2002) Am J Cardiol E Aminbakhsh, A (1999) Clin Invest Med
 C Oren, A (2003) Arch Intern Med.

See User Guide for complete references. All reference data is 10mm distal CCA and is primarily from white populations with no coronary history. Consult your Doctor for information on race differences.