

SonoCalc™ IMT Scan Report

Common Carotid Artery Intima-Media Thickness (IMT) V 3.0.0.1

GRIFFITH, DANIEL

Age at Exam: 72
 Gender: M
 Ethnic Origin: White or Other
 Patient ID: 03-27-50 M
 Exam. Date: 10-17-2022
 Report Created: 10-24-2022
 Referring Dr.: @779

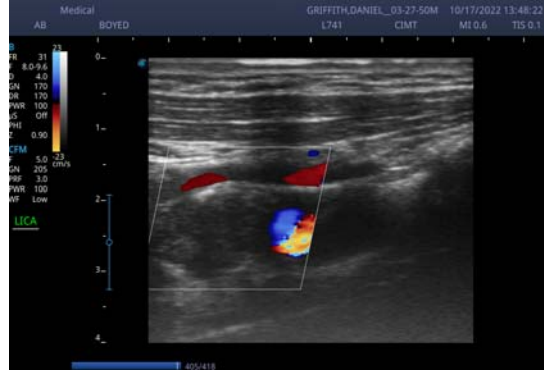

Average CCA Mean IMT:

Average of individual mean IMT measurements

1.359mm

Average CCA Mean IMT Compared to Male Population

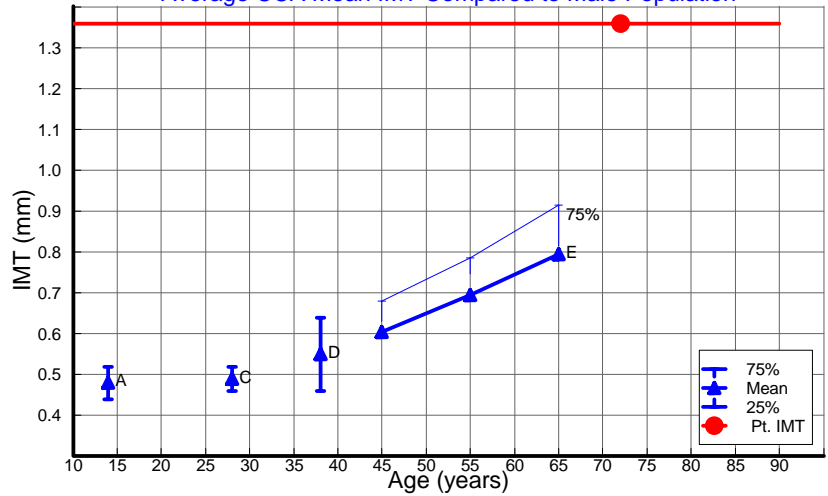

Average CCA Max Region IMT:

Average of individual 1 mm Max Region measurements

1.722mm

Average CCA Max Region IMT Compared to Male Population



Comments:

Right CCA 1.5 H*; Bulb 4.2 E; Internal Carotid 3.4 H
 Left CCA 2.4 H; Bulb 3.9 H; Internal Carotid **
 Doppler was used bilaterally.*near wall; Multiple RICA plaque of
 at least 2.7 H; Right Carotid Stenosis > 50% possible.
 Complete Doppler Flow study may be considered if clinically
 indicated. NOTE: Left ICA appears to be
 occluded/tech.

A Tonstad, S (1996) Arterioscler Thromb D Tonstad, S (1998) Eur J Clin Invest
 B Urbina, E (2002) Am J Cardiol E Aminbakhsh, A (1999) Clin Invest Med
 C Oren, A (2003) Arch Intern Med.

See User Guide for complete references. All reference data is 10mm distal CCA
 and is primarily from white populations with no coronary history. Consult your
 Doctor for information on race differences.

SonoCalc™ IMT



Your Doctor should interpret this IMT result in conjunction with your other risk factors. Medical decision making takes a multitude of factors into account, and risk factor modification should be made in consultation with your Doctor .