

SonoCalc™ IMT Scan Report

Common Carotid Artery Intima-Media Thickness (IMT) V 3.0.0.1

VEGLIANTE, CHRISTOPHER

Age at Exam: 65
 Gender: M
 Ethnic Origin: White or Other
 Patient ID: 01-21-59 M
 Exam. Date: 10-11-2024
 Report Created: 10-14-2024
 Referring Dr.: @746

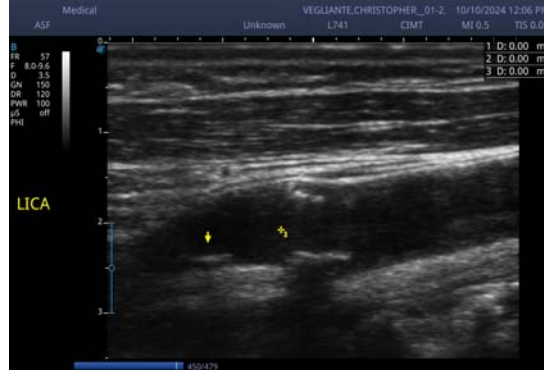

Average CCA Mean IMT:

Average of individual mean IMT measurements

1.098mm

Average CCA Mean IMT Compared to Male Population

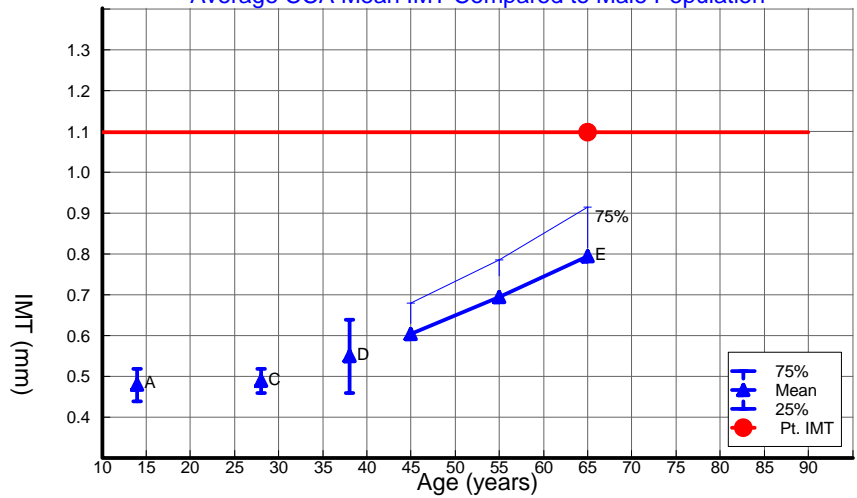

Average CCA Max Region IMT:

Average of individual 1 mm Max Region measurements

1.261mm

Average CCA Max Region IMT Compared to Male Population



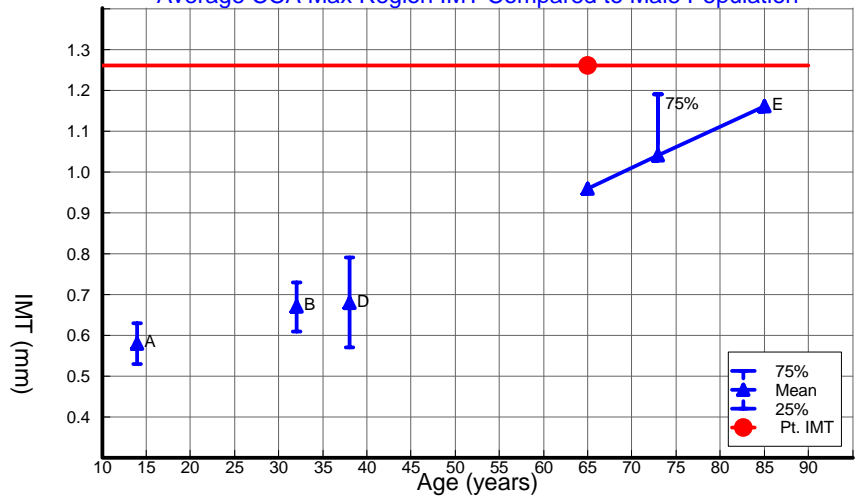

Comments:

Right CCA 1.3 H; Bulb 1.9 H; Internal Carotid 1.8 H
 Left CCA 1.3 H; Bulb 3.5 H; Internal Carotid 3.0 H*
 Doppler was used bilaterally. Incidental finding of 1.8 H plaque
 Mid RCCA, outside of protocol area. Multiple LCB plaque of at
 east 3.1 H;
 *near wall; Left carotid stenosis>50%possible,complete doppler
 study
 may be considered if clinically
 indicated.

A Tonstad, S (1996) Arterioscler Thromb D Tonstad, S (1998) Eur J Clin Invest
 B Urbina, E (2002) Am J Cardiol E Aminbakhsh, A (1999) Clin Invest Med
 C Oren, A (2003) Arch Intern Med.

See User Guide for complete references. All reference data is 10mm distal CCA
 and is primarily from white populations with no coronary history. Consult your
 Doctor for information on race differences.