

SonoCalc™ IMT Scan Report

Common Carotid Artery Intima-Media Thickness (IMT) V 3.0.0.1

FOSTER, DWIGHT

Age at Exam: 70
 Gender: M
 Ethnic Origin: White or Other
 Patient ID: 09-30-54 M
 Exam. Date: 10-19-2024
 Report Created: 10-29-2024
 Referring Dr.: @739

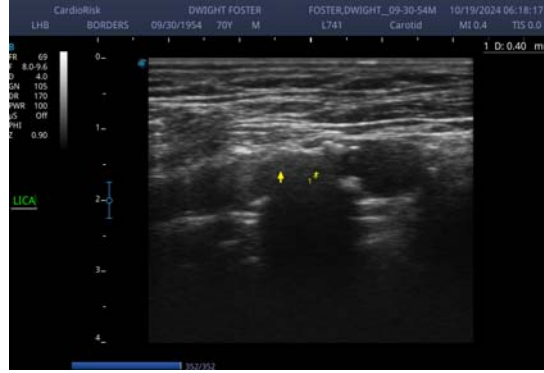

Average CCA Mean IMT:

Average of individual mean IMT measurements

0.680mm

Average CCA Mean IMT Compared to Male Population

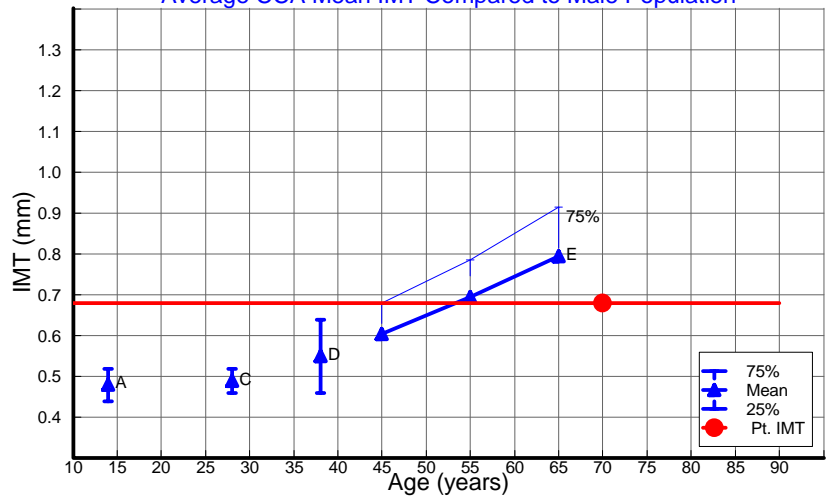

Average CCA Max Region IMT:

Average of individual 1 mm Max Region measurements

0.843mm

Average CCA Max Region IMT Compared to Male Population

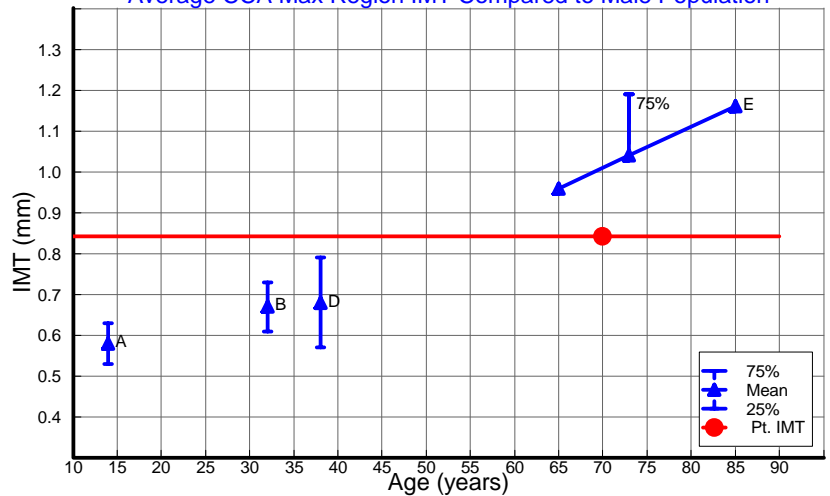

Comments:

Right CCA 10*; Bulb 2.4 E; Internal Carotid 3.3 E
 Left CCA 1.8 H*; Bulb 3.3 E**; Internal Carotid 2.3 E
 Doppler was used bilaterally.*near wall;**trv view; Bilateral Carotid Stenosis > 50% possible. Complete Doppler Flow study may be considered if clinically indicated; Incidental finding of 3.8 H plaque Mid LCCA, outside of protocol area. Multiple LCB plaque of at least 1.8 H;

A Tonstad, S (1996) Arterioscler Thromb D Tonstad, S (1998) Eur J Clin Invest
 B Urbina, E (2002) Am J Cardiol E Aminbakhsh, A (1999) Clin Invest Med
 C Oren, A (2003) Arch Intern Med.

See User Guide for complete references. All reference data is 10mm distal CCA and is primarily from white populations with no coronary history. Consult your Doctor for information on race differences.

SonoCalc™ IMT



Your Doctor should interpret this IMT result in conjunction with your other risk factors. Medical decision making takes a multitude of factors into account, and risk factor modification should be made in consultation with your Doctor .