

# SonoCalc™ IMT Scan Report

Common Carotid Artery Intima-Media Thickness (IMT) V 3.0.0.1

## IRONS, DONALD

Age at Exam: 75  
 Gender: M  
 Ethnic Origin: White or Other  
 Patient ID: 05-25-47 M  
 Exam. Date: 07-21-2022  
 Report Created: 07-31-2022  
 Referring Dr.: @748

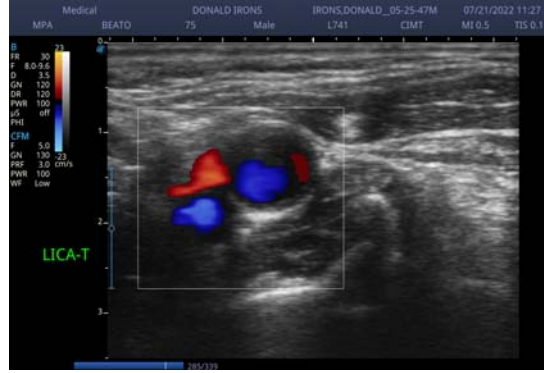

### Average CCA Mean IMT:

Average of individual mean IMT measurements

**0.931mm**

Average CCA Mean IMT Compared to Male Population

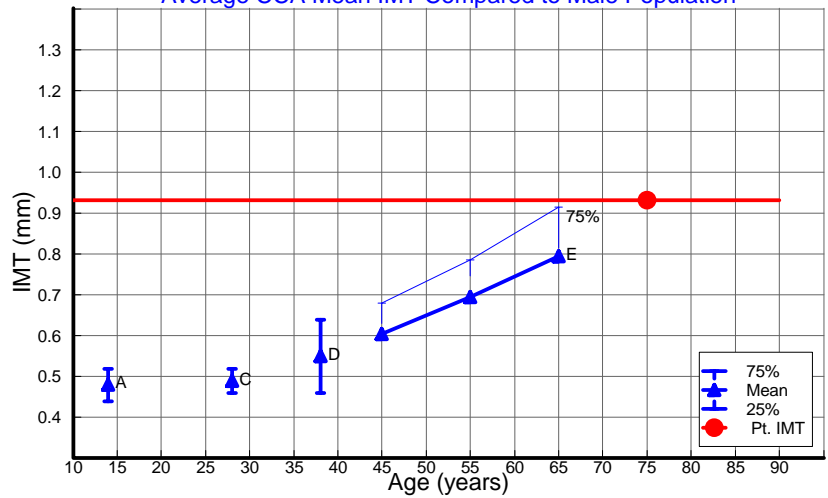

### Average CCA Max Region IMT:

Average of individual 1 mm Max Region measurements

**1.148mm**

Average CCA Max Region IMT Compared to Male Population

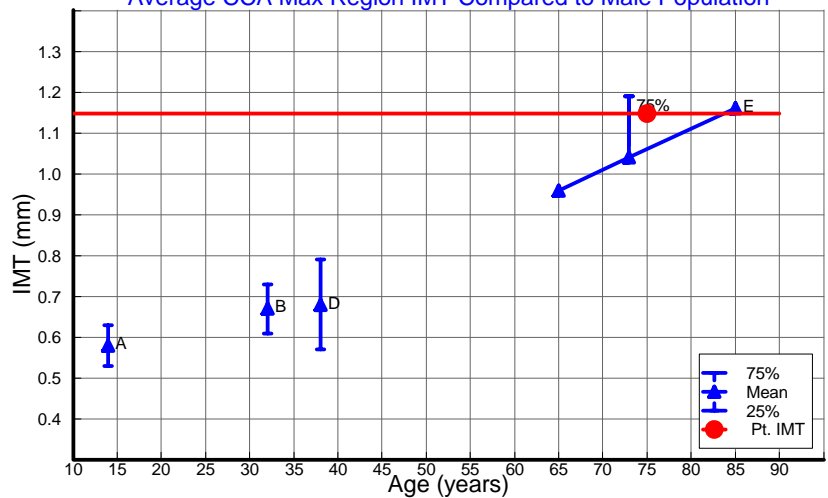

### Comments:

Right CCA 1.3 H; Bulb 3.3 E; Internal Carotid 3.8 H  
 Left CCA 1.1; Bulb 2.8 E; Internal Carotid 4.5 H\*\*  
 Doppler was used bilaterally.\*near wall;\*\*trv view; Multiple RCB plaque of at least 1.9 H\*;Multiple RICA plaque of at least 1.9 H\*; RCB/RICA saddle plaque on both near and far walls; Multiple LCB plaque of at least 2.7 H;Multiple LICA plaque of at least 1.5 H;

A Tonstad, S (1996) Arterioscler Thromb D Tonstad, S (1998) Eur J Clin Invest  
 B Urbina, E (2002) Am J Cardiol E Aminbakhsh, A (1999) Clin Invest Med  
 C Oren, A (2003) Arch Intern Med.  
 See User Guide for complete references. All reference data is 10mm distal CCA and is primarily from white populations with no coronary history. Consult your Doctor for information on race differences.