

# SonoCalc™ IMT Scan Report

Common Carotid Artery Intima-Media Thickness (IMT) V 3.0.0.1

## LABRECQUE, BRADLEY

Age at Exam: 68  
 Gender: M  
 Ethnic Origin: White or Other  
 Patient ID: 07-16-56 M  
 Exam. Date: 03-11-2025  
 Report Created: 03-20-2025  
 Referring Dr.: @798

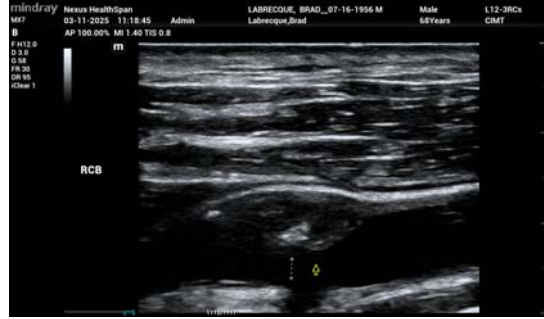

### Average CCA Mean IMT:

Average of individual mean IMT measurements

**0.938mm**

Average CCA Mean IMT Compared to Male Population

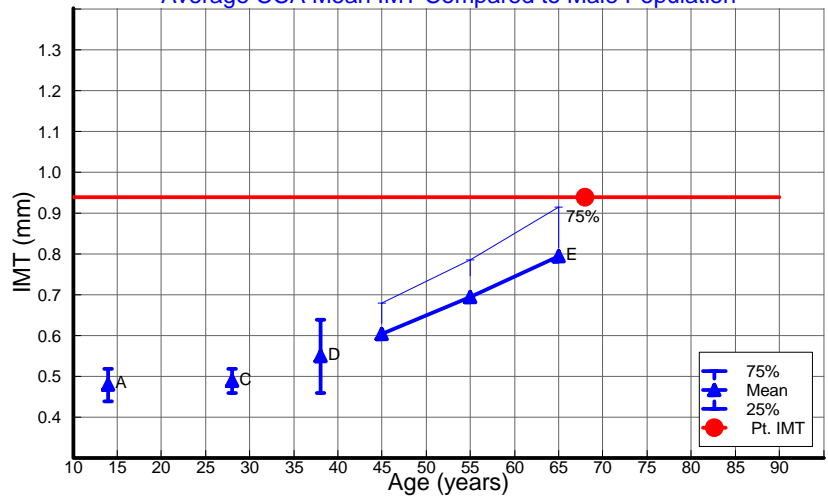

### Average CCA Max Region IMT:

Average of individual 1 mm Max Region measurements

**1.112mm**

Average CCA Max Region IMT Compared to Male Population

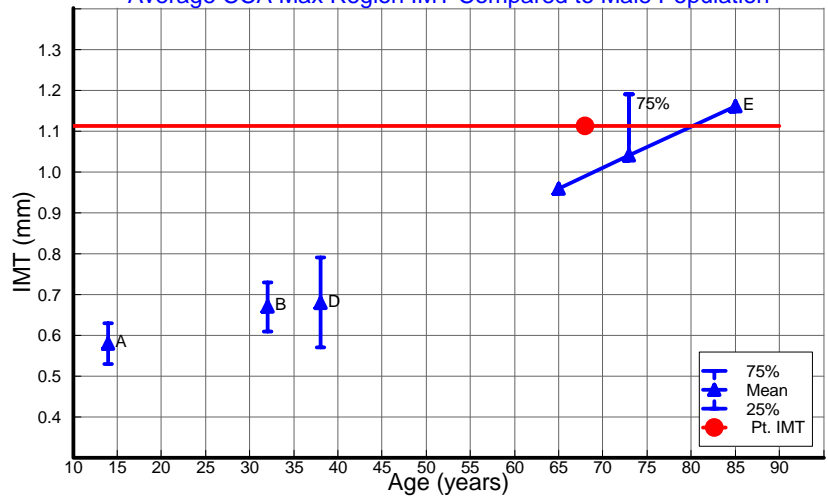

### Comments:

Right CCA 1.2; Bulb 6.2 H; Internal Carotid 5.8 H  
 Left CCA 1.0; Bulb 2.1 H; Internal Carotid 1.6 H  
 Doppler was used bilaterally. RCB/RICA saddle plaque; Right Carotid Stenosis > 50% possible. Complete Doppler Flow study may be considered if clinically indicated; Incidental finding of 1.9 H plaque Mid LCCA, outside of protocol area. Multiple LICA plaque of at least 1.3 H;

A Tonstad, S (1996) Arterioscler Thromb D Tonstad, S (1998) Eur J Clin Invest  
 B Urbina, E (2002) Am J Cardiol E Aminbakhsh, A (1999) Clin Invest Med  
 C Oren, A (2003) Arch Intern Med.

See User Guide for complete references. All reference data is 10mm distal CCA and is primarily from white populations with no coronary history. Consult your Doctor for information on race differences.