

SonoCalc™ IMT Scan Report

Common Carotid Artery Intima-Media Thickness (IMT) V 3.0.0.1

CHESSE, DARLENE

Age at Exam: 67
 Gender: F
 Ethnic Origin: White or Other
 Patient ID: 07-15-57 F
 Exam. Date: 02-11-2025
 Report Created: 02-20-2025
 Referring Dr.: @798

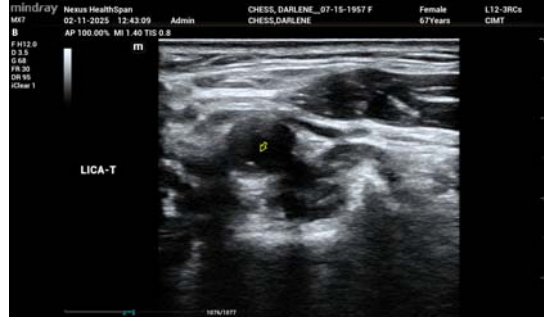

Average CCA Mean IMT:

Average of individual mean IMT measurements

0.897mm

Average CCA Mean IMT Compared to Female Population

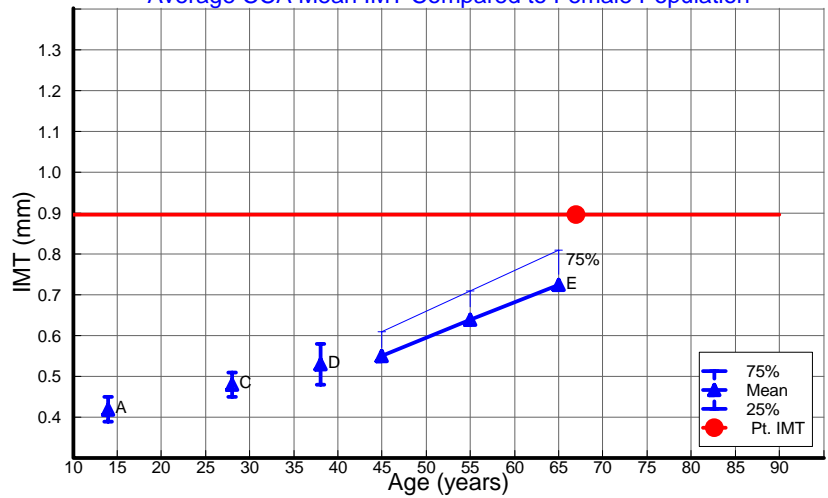

Average CCA Max Region IMT:

Average of individual 1 mm Max Region measurements

1.114mm

Average CCA Max Region IMT Compared to Female Population



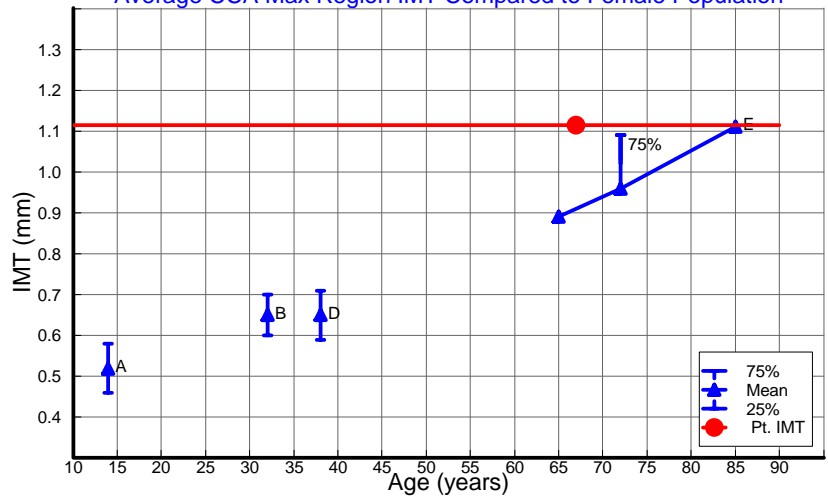

Comments:

Right CCA 1.1; Bulb 2.0 H*; Internal Carotid 1.5 H
 Left CCA 2.0 H*; Bulb 2.2 H*; Internal Carotid 2.2 H*
 Doppler was used bilaterally.*trv view; **near wall; Incidental finding of 1.8 H plaque Mid LCCA, outside of protocol area. Multiple LICA plaque of at least 1.5H Left Carotid Stenosis>50%possible,?ECAvsICA Doppler Flow study may be considered if clinically indicated

A Tonstad, S (1996) Arterioscler Thromb D Tonstad, S (1998) Eur J Clin Invest
 B Urbina, E (2002) Am J Cardiol E Aminbakhsh, A (1999) Clin Invest Med
 C Oren, A (2003) Arch Intern Med.

See User Guide for complete references. All reference data is 10mm distal CCA and is primarily from white populations with no coronary history. Consult your Doctor for information on race differences.